

International Journal of Anesthetics and Anesthesiology

CASE REPORT

The Trapezius Plane Block: Extended Use in Perioperative Pain Management in Nerve Transfer Surgeries

Chandini Kukanti, MBBS, MD^{*}, Sravani Jakkireddy, MBBS, MD and Prateek Arora, MD, PDCC



Kukanti et al. Int J Anesthetic Anesthesiol 2024, 11:172

DOI: 10.23937/2377-4630/1410172

Volume 11 | Issue 1

Open Access

Department of Anaesthesiology, All India Institute of Medical Sciences Raipur, India

*Corresponding author: Dr. Chandini K, MBBS, MD, Department of Anaesthesiology, All India Institute of Medical Sciences Raipur, India, Tel: 9361419889

Abstract

Background: Nerve transfer surgery has emerged as a promising approach to restoring function in paralyzed muscles. The Trapezius Plane Block (TPB) blocks the thoracic branches of the posterior primary rami, providing extended analgesia in nerve transfer surgeries.

Case summary: The case report describes analgesia profiling of a young man who suffered traumatic panbrachial plexus injury and underwent a spinal accessory nerve to the suprascapular nerve transfer. TPB was utilized as a part of multimodal analgesia.

Conclusion: TPB represents an advancement in regional anaesthesia, providing extended analgesia and reducing opioid consumption. TPB can promote patient comfort and facilitate early mobilization.

Keywords

Trapezius Plane Block, Nerve transfer surgery, Neuromonitoring, Fascial plane block

Abbreviations

TPB: Trapezius Plane Block; ASA: American Society of Anaesthesiology; S-LANSS: Self-Assessment Leeds Assessment of Neuropathic Symptoms and Signs Pain Scale; PEEP: Positive End Expiratory Pressure; BIS: Bispectral Index; IV: Intravenous; NRS: Numerical Rating Scale; VAS: Visual Analog Scale

Introduction

In recent times, nerve transfer surgeries have gained increasing popularity as an effective means of restoring function in paralyzed muscles. Nerve transfer surgery involves implanting a functional peripheral nerve to supply a paralyzed muscle, thereby bypassing the damaged nerve [1]. Transfer of the spinal accessory nerve to the suprascapular nerve is a common procedure performed to reestablish shoulder motion in patients with total brachial plexus palsy and is often performed via a dorsal approach through a suprascapular incision [2,3]. Neuromonitoring with a peripheral nerve stimulator is desired for intraoperative identification of the nerve. Conventional general anaesthesia with muscle relaxants can interfere with neuromonitoring. Intraoperative nerve stimulation can also lead to an increased incidence of postoperative pain. Successful outcomes of these surgeries depend upon many factors, such as precise identification of the target nerve to be transferred, adequate perioperative pain control and implementation of early rehabilitation [4]. Hence, pain management plays a crucial role. Adequate intraoperative analgesia can reduce the requirement for opioid analgesics and reduces the incidence of complications such as nausea, constipation and postoperative respiratory depression. Adequate postoperative pain management can optimize patient comfort, promote early recovery and reduces postoperative complications [5]. It can also decrease the length of hospital stay, thereby reducing the costs of healthcare and enhancing resource utilization. One emerging technique that holds promise in this domain is the Trapezius Plane Block (TPB), a regional anaesthetic technique that targets the thoracic branches of the posterior primary rami. It can provide effective pain relief in surgeries involving the Trapezius muscle. It



Citation: Kukanti C, Jakkireddy S, Arora P (2024) The Trapezius Plane Block: Extended Use in Perioperative Pain Management in Nerve Transfer Surgeries. Int J Anesthetic Anesthesiol 11:172. doi. org/10.23937/2377-4630/1410172

Accepted: February 27, 2024: Published: February 29, 2024

Copyright: © 2024 Kukanti C, et al. This is an open-access article distributed under the terms of the Creative Commons Attribution License, which permits unrestricted use, distribution, and reproduction in any medium, provided the original author and source are credited.

involves the deposition of local anaesthetic solution into the plane between the superior aspect of the trapezius muscle and the superficial fascia covering the muscle [6]. Initially, it was described in shoulder surgeries and is commonly used for chronic pain interventions. This case report highlights the potential benefit of the use of TPB in perioperative pain management for a Dorsal Approach to Spinal Accessory to Suprascapular Nerve Transfer in a patient with a brachial plexus injury.

Informed written consent was obtained from the patient for the use of the patient's data and images for publication.

Case Description

A 27-year-old male, weighing 68 kg patient sustained a pan right brachial plexus injury following a road traffic accident 10 months back. The patient had motor weakness in the right upper limb with a power of 0/5 in the right shoulder, elbow, wrist and fingers. The patient was unable to perform shoulder abduction, adduction and external rotation. The primary goal of the surgery was to restore function in the right shoulder and a nerve transfer of the right Spinal Accessory nerve to the right Suprascapular nerve was planned. The patient did not have any other concomitant injuries and was free from chronic illness and was categorized under American Society of Anaesthesiology (ASA) physical status 2. He complained of pain over the right upper limb ever since the accident, which was burning in nature, associated with numbness and tingling, which was poorly controlled on over-the-counter analgesics. His pain was 5/10 on the numerical rating scale and the Self-Assessment Leeds Assessment of Neuropathic Symptoms and Signs (S-LANSS) Pain Scale was more than 12. In the operating room, ASA standard monitors and Bispectral Index (BIS) monitoring were attached. General anaesthesia was induced using the following medications, Inj. Glycopyrrolate 0.2 mg Intravenous (IV), Inj. Midazolam 1 mg IV, Inj. Fentanyl 70 mcg IV followed by Propofol infusion was initiated with a Target control infusion pump using the Marsh protocol, with a target plasma concentration of 4 mcg/ml. Simultaneously preoxygenation was done with 100% oxygen and following a loss of consciousness and a BIS of 40, Inj. Succinylcholine 100 mg IV was administered, and a cuffed endotracheal tube was placed. The patient was put on a volumecontrolled mode of ventilation with tidal volume 420 ml, frequency 12 per minute and Positive End Expiratory Pressure (PEEP) 4 hPa. The patient was then placed in the prone position. Thereafter, a right-sided trapezius plane block with 0.2% Ropivacaine 20 ml and Dexamethasone 4 mg was given under ultrasound guidance (Figure 1). Propofol infusion was continued, and the target plasma concentration was titrated between 3 mcg/ml to 4 mcg/ml based on the hemodynamic parameters and a target BIS of 40-60. Intraoperatively, the parameters noted were heart rate, non-invasive blood pressure, SpO₂ and BIS. An incision was given for the posterior/ dorsal approach to the spinal accessory nerve as shown in Figure 2A. The suprascapular area was dissected, the supraspinatus ligament was identified (Figure 2B) and the right suprascapular nerve was isolated. Thereafter, a peripheral nerve stimulator was employed for precise identification of the spinal accessory nerve. A current of 3.5 mAmp was delivered to the nerve, and twitches were noted in the trapezius muscle, indicating that

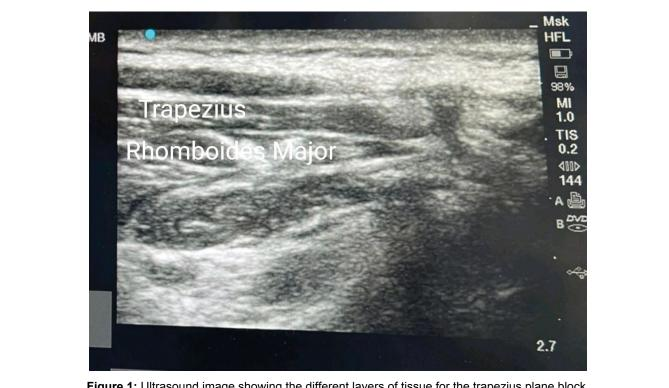

Figure 1: Ultrasound image showing the different layers of tissue for the trapezius plane block.

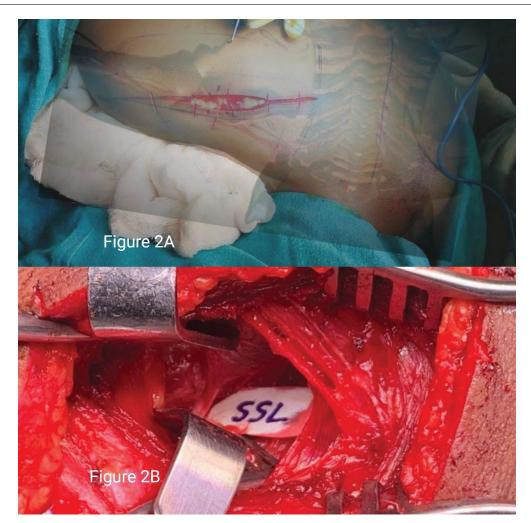

Figure 2: (a) Illustration showing the surgical incision for the dorsal approach for the spinal accessory to suprascapular nerve transfer with the patient in prone position. The bony landmarks such as the spine and scapula have been overlapped onto the surgical image, to add perspective; (b) Image of the surgical field showing the supraspinatus ligament (SSL).

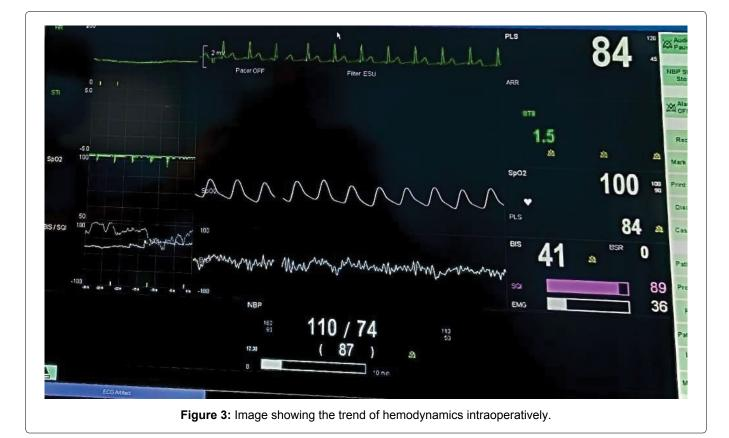

the fascial plane block administered did not interfere with the use of the nerve stimulator intraoperatively. The intraoperative course was uneventful, and the hemodynamics remained within 20% of the patient's baseline (Figure 3). The total duration of surgery was 3.5 hours, thereafter the patient was weaned from mechanical ventilation and shifted to the postanesthesia care unit. The Numerical Rating Scale (NRS) score at 1-hour postoperative period was 1 and at 6 hours postoperative period was 2. The analgesia plan included intravenous acetaminophen 1 gram eight hourly, Tab pregabalin + nortryptomer (75/10 mg) at bedtime and 50 mg of tramadol IV for breakthrough pain. The time to first rescue analgesia was 14 hours. The cumulative dose of tramadol required in the first 72 hours of surgery was 200 mg. The patient was discharged on the 5th postoperative day and was enrolled in a neurorehabilitation program at our Centre and is presently being managed on an outpatient basis.

Discussion

The prognosis of nerve transfer surgeries depends upon many factors. The provision of adequate intraoperative and postoperative analgesia can have a huge positive impact in such cases. Any new technique employed should have the main advantage of non-interference with the use of a peripheral nerve stimulator. Successful administration of trapezius plane block has been shown to decrease the intraoperative requirement of opioid analgesics. The main advantage of this block is its efficacy in nerve transfer surgeries without interference with the use of a peripheral nerve stimulator. The provision of adequate analgesia also maintains hemodynamic stability throughout the surgery. The use of TPB was earlier described in myofascial pain, where administration of local anaesthetic in the interfacial plane was shown to reduce the Visual Analog Scale score (VAS) post-injection [7]. The TPB has also been used in superficial surgeries of the posterior hemithorax and has been concluded to have a wider area of analgesia when compared to infiltration of local anaesthetic at the surgical site [6]. As the use of TPB in nerve transfer surgeries gains traction, further research is warranted to optimize the technique's efficacy and determine its long-term benefits. Studies focusing on patients' postoperative pain outcomes, postoperative rehabilitation, and quality of life measures will help elucidate the full potential of TPB as part of a comprehensive perioperative pain management strategy.

Authors Contribution

Chandini Kukanti: This author helped in manuscript preparation, literature search and image editing; Sravani Jakkireddy: This author helped in data collection and manuscript preparation; Prateek Arora: This author helped in conceptualization, conduct of the block and manuscript review.

Conflict of Interests

None.

References

- 1. Karamanos E, Rakitin I, Dream S, Siddiqui A (2018) Nerve transfer surgery for penetrating upper extremity injuries. The Permanete Journal 22.
- Tahir H, Osama M, Beg MSA, Ahmed M (2022) Comparison of anterior vs. dorsal approach for spinal accessory to suprascapular nerve transfer in patients with a brachial plexus injury and its outcome on shoulder function. Cureus 14: e26543.
- Bertelli JA, Ghizoni MF (2016) Results of spinal accessory to suprascapular nerve transfer in 110 patients with complete palsy of the brachial plexus. J Neurosurg Spine 24: 990-995.
- 4. Girffin MF, Malahias M, Hindocha S, Khan WS (2014) Peripheral nerve injury: Principles for repair and regeneration. Open Orthop J 8: 199-203.
- Chitnis SS, Tang R, Mariano ER (2020) The role of regional analgesia in personalized postoperative pain management. Korean J Anesthesiol 73: 363-371.
- Del Buono R, Costa F, Pascarella G, Basso V, Doyle JD, et al. (2018) The trapezius plane block: A technique for regional anaesthesia of the superficial posterior thorax. European Journal of Anaesthesiology 35: 401-402.
- Domingo T, Blasi J, Casals M, Mayoral V, Ortiz-Sagristá JC, et al. (2011) Is interfascial block with ultrasound-guided puncture useful in treatment of myofascial pain of the trapezius muscle? Clin J Pain 27: 297-303.

