Yadav et al. Clin Med Img Lib 2023, 9:223 DOI: 10.23937/2474-3682/1510223

Volume 9 | Issue 2





# **Clinical Medical Image Library**

**CLINICAL IMAGE** 

# Transient Ipsilateral Horner's Syndrome after Ultrasound Guided Interscalene Brachial Plexus Nerve Block

Monica Yadav, MD1, Yudhyavir Singh, MD2 and Abhishek Singh, MD2\*

<sup>1</sup>Senior Resident, Department of Anesthesiology, Pain Medicine and Critical Care, Jai Prakash Narayan Apex Trauma Center, All India institute of Medical Sciences, New Delhi, India

<sup>2</sup>Assistant Professor, Department of Anesthesiology, Pain Medicine and Critical Care, Jai Prakash Narayan Apex Trauma Center, All India institute of Medical Sciences, New Delhi, India

\*Corresponding author: Abhishek Singh, MD, Department of Anesthesiology, Pain Medicine and Critical Care, Jai Prakash Narayan Apex Trauma Center, All India institute of Medical Sciences, Room no 216, JPNATC, AllMS, New Delhi, 110029, India, Tel: +918287652624

## Introduction

The brachial plexus which innervates the upper limb has afferent from the cervical and thoracic part of the spinal cord. Due to its proximity to the other important vascular and nervous structures, which is mainly responsible for the post block complications like temporary paralysis of the phrenic, recurrent laryngeal nerves or Horner's syndrome [1,2].

Horner's Syndrome consists of the set of signs and symptoms which manifest due to the blockade of the ipsilateral sympathetic pathway that innervates head, face and eye. It mainly presents with the triad of ptosis, miosis and anhidrosis [3]. Various studies have reported occurrence of Horner syndrome after interscalene brachial plexus block to be between 4-37.5% depending upon block technique, drug volume, concentration, and mode of delivery like a single bolus injection or a continuous infusion [4].

We describe a case of 22 years young male weighing 65 kg, with no comorbidities, having proximal humerus fracture was planned for open reduction and internal fixation. Plan of anesthesia was ultrasound (US) guided interscalene brachial plexus block. Block preparation was done as per institutional protocols. Block was performed with the patient in supine position with the patient's head facing away from the side to be blocked. The knowledge of anatomical landmarks substantially facilitates and shortens the time to obtain the desired

ultrasound image for an in-plane approach. Under all aseptic and antiseptic precautions, and under the guidance of US, anatomical land marks were identified. The tissue space between anterior and middle scalene muscles was identified. The needle was inserted inplane toward the brachial plexus. A small volume of saline is injected through the needle to confirm proper needle placement. After confirmation, Inj. Ropivacaine (0.5%, 20 ml) was given. After ten minutes, patient started to develop redness in eye (Figure 1A, Chemosis), unequal pupil size (Figure 1B, Miosis) and dropping of eyelid (Figure 1C, Ptosis) of same side where block was performed. The above clinical triad was suggestive of Horner's syndrome. The patient was observed in preoperative area and symptoms resolved by the time surgery were done. Postoperative course was uneventful.

# **Conflict of Interest**

None.

## **Financial Disclosure**

None.

#### References

- Borgeat A, Dullenkopf A, Ekatodramis G, Nagy L (2003) Evaluation of the lateral modifi ed approach for continuous interscalene block after shoulder surgery. Anesthesiology 99: 436-442.
- 2. Vester-Andersen T, Christiansen C, Hansen A, Sorensen



Citation: Yadav M, Singh Y, Singh A (2023) Transient Ipsilateral Horner's Syndrome after Ultrasound Guided Interscalene Brachial Plexus Nerve Block. Clin Med Img Lib 9:223. doi.org/10.23937/2474-3682/1510223

Accepted: August 29, 2023; Published: August 31, 2023

**Copyright:** © 2023 Yadav M, et al. This is an open-access content distributed under the terms of the Creative Commons Attribution License, which permits unrestricted use, distribution, and reproduction in any medium, provided the original author and source are credited.

DOI: 10.23937/2474-3682/1510223 ISSN: 2474-3682

- M, Meisler C (1981) Interscalene brachial plexus block: Area of analgesia, complications and blood concentrations of local anesthetics. Acta Anaesthesiol Scand 25: 81-84.
- 3. Alzahrani T, Alnajjar M, Algarni AD, Al-Ahaideb A (2014) Delayed Horner's syndrome following ultrasound- guided interscalene brachial plexus block. Saudi J Anaesth 8: 121-123.
- 4. Schwalbert A, de PaduaResende Filho' D (2021) 189 A case of horner's syndrome after ultrassom-guided interscalene brachial plexus block. Regional Anesthesia & Pain Medicine 70: A99-A100.

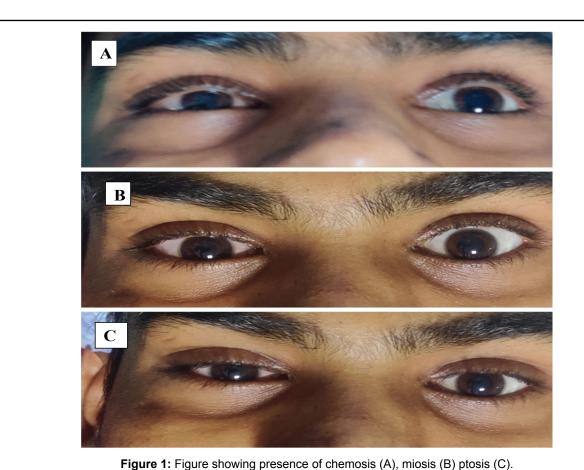

CLINMED
INTERNATIONAL LIBRARY