

IMAGE ARTICLE

A Rare Differential of a Large Abdominal Swelling!

Alhad Mulkalwar*, Sujay Jaju and Jignesh Gandhi

Department of General Surgery, Seth Gordhandas Sunderdas Medical College and King Edward Memorial Hospital, Mumbai, India

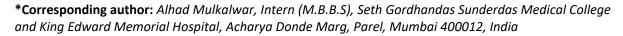

A 42-year-old male presented with a gradually increasing round abdominal swelling following a blunt trauma to the abdomen 2 weeks back. The swelling was about 5 cm in size when first noticed, which gradually

increased to its present size of around 20 cm (Figure 1). The swelling was accompanied with mild pain and discomfort, which increased with increase in size of the swelling. Clinical examination and radiological

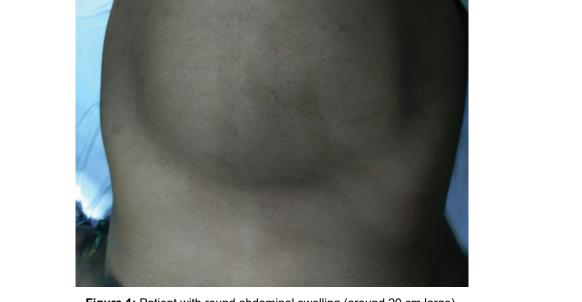

Figure 1: Patient with round abdominal swelling (around 20 cm large).



Citation: Mulkalwar A, Jaju S, Gandhi J (2021) A Rare Differential of a Large Abdominal Swelling!. Clin Med Img Lib 7:187. doi.org/10.23937/2474-3682/1510187 **Accepted:** October 01, 2021; **Published:** October 03, 2021

Copyright: © 2021 Mulkalwar A, et al. This is an open-access content distributed under the terms of the Creative Commons Attribution License, which permits unrestricted use, distribution, and reproduction in any medium, provided the original author and source are credited.

Mulkalwar et al. Clin Med Img Lib 2021, 7:187

DOI: 10.23937/2474-3682/1510187

Volume 7 | Issue 4 Open Access

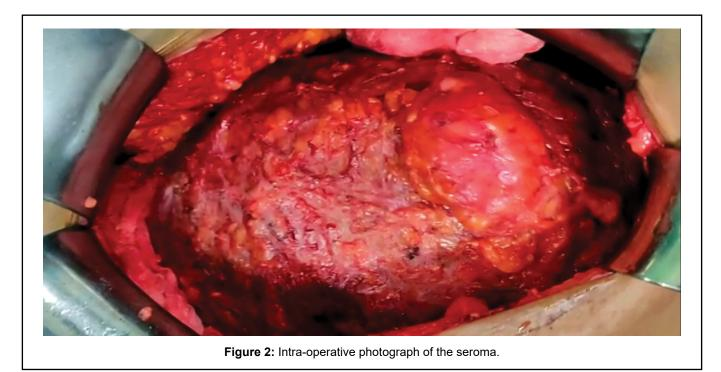

investigations revealed a large abdominal seroma. Owing to the size of the seroma the patient had to undergo a minor surgical procedure for complete removal of the seroma (Figure 2).

A seroma is a fluid build-up under the surface of the skin. It may develop after a surgical procedure, most

often at the site of the surgical incision or after suffering a blunt trauma as in this case. The fluid may start collecting upto several weeks after the incident. Minor, small seromas don't always need surgical treatment as the fluid would be reabsorbed naturally. Larger ones may require drainage, while very few others may require a surgery for the same.