



## RESEARCH ARTICLE

## Metabolic Diseases and Crystal Induced Arthropathies Technic of Non-Staining Histologic Sections - A Comparative Study of Standard Stains and Histochemical Reactions

Miklós Bély<sup>1</sup> and Ágnes Apáthy<sup>2</sup>

<sup>1</sup>Department of Pathology, Hospital of the Order of the Brothers of Saint John of God in Budapest, Hungary

<sup>2</sup>Department of Rheumatology, St. Margaret Clinic, Budapest, Hungary



\*Corresponding author: Miklós Bély, M.D., Ph.D., D.Sc. Acad. Sci. Hung, Department of Pathology, Hospital of the Order of the Brothers of Saint John of God, H- 1027 Budapest, Frankel L. 17-19, Hungary, Tel: +361-438-8491; 063-0219-4142

### Abstract

Arthropathy induced by monosodium salt of uric acid [ $C_5H_4N_4O_3$ ] (MSU) (gout), by calcium pyrophosphate dihydrate [ $Ca_2P_2O_7 \cdot 2H_2O$ ] (CPPD) crystals (chondrocalcinosis, pseudogout, pyrophosphate arthropathy) and arthropathy induced by hydroxyapatite [ $Ca_5(PO_4)_3(OH)$ ] (HA) crystals (apatite rheumatism, hydroxyapatite arthritis, calcifying tenosynovitis, Milwaukee syndrome, calcific tendinitis, calcific periarthritis) are regarded as distinct clinical entities. The solubility of MSU, CPPD and HA crystals in conventional fixatives (aqueous formaldehyde solution), in alcohol, acetone, and xylene or in solutions of dyes vary. The crystals in tissues may dissolve during fixation in aqueous formaldehyde solution, embedding in paraffin or during staining. Only those minerals or crystals can be detected microscopically with stains or histochemical reactions which remain in tissue sections after fixation, paraffin embedding or staining. The probability of identification of crystals is much higher in unstained sections viewed under polarized light than in traditionally stained ones. The aim of this study was to compare the “non-staining” technique according to Bély and Apáthy (2013) with worldwide accepted stains and histochemical methods: hematoxylin-eosin (H-E) staining, Gömöri's methenamine silver method, Schultz staining, Alizarin red S staining, and von Kossa's reaction in tissue samples of patients with clinically diagnosed gout, chondrocalcinosis and apatite rheumatism in order to demonstrate the effectivity of crystal detections by these standard methods in comparison with the non-staining technique.

**Patients and methods:** One hundred and five (105) tissue samples of 47 patients with clinically diagnosed gout, 25 tissue samples of 16 patients with clinically diagnosed chondrocalcinosis, and 19 tissue samples of 4 patients with clinically diagnosed apatite rheumatism were studied. The

tissue blocks were fixed in an 8% aqueous solution of formaldehyde [ $CH_2(OH)_2$ ] at pH 7.6 for > 24 hours at room temperature (20 °C) and embedded in paraffin. Serial tissue sections (5 microns thin) were cut. Using Bély and Apáthy's “non-staining” technique, the fixation of tissue blocks, and embedding were the same as with the standard stainings and reactions. Unstained tissue sections were deparaffinized, mounted and cover slipped with Canada balsam. The standard and unstained sections were examined with a professional polarizing light microscope (Olympus BX51).

**Results and conclusions:** Bély and Apáthy's non-staining technique was more effective: MSU was demonstrated in 83 (79.05% of 105) tissue samples of 37 (78.72% of 47) patients; CPPD in 15 (60.00% of 25) tissue samples of 10 (62.50% of 16) patients. HA crystals were detected exclusively with this method: in all tissue samples (in 19 of 19; 100.0%) of all patients (in 4 of 4; 100.0%), none with the traditional stains and reactions. The non-staining technique is a simple and very effective method to demonstrate crystal deposits in tissue samples. Handbooks of histologic methods and histochemistry do not mention this simple technique. In case of clinically or histologically suspected metabolic or crystal-induced diseases it is advisable to analyze unstained tissue sections as well, supplemented with the traditional hematoxylin-eosin stained ones. This approach may also be useful in other crystal deposition induced diseases or identification of foreign bodies and refractile artefacts.

### Keywords

Non-staining technique, Tradicional stainings and histochemical methods, Gout, Chondrocalcinosis, Apatite rheumatism

## Abbreviations

HE: Hematoxylin Eosin; MSU: Monosodium Urate-  $[C_5H_4N_4O_3]$ ; CPPD: Calcium Pyrophosphate Dehydrate-  $[Ca_2P_2O_7 \cdot 2H_2O]$ ; HA: Calcium Hydroxyapatite-  $[Ca_5(PO_4)_3(OH)]$

## Introduction

Metabolic diseases and crystal induced arthropathies are characterized by deposits of crystal and/or non-crystalline (amorphous) calcium phosphates in synovial membranes (synovium) and periarticular soft tissues. Bone and cartilage may also be involved, and crystals may be present in the synovial fluid as well. Foreign bodies and refractile artefacts may vary the histopathological findings. Different crystals (with or with-

out foreign bodies and/or refractile artefacts) may exist simultaneously in synovial fluid, synovium or adjacent bone and cartilage. Most common crystals and foreign bodies are summarized in Table 1 [1-3].

Arthropathy induced by monosodium salt of uric acid  $[C_5H_4N_4O_3]$  (MSU) (gout), by calcium pyrophosphate dihydrate  $[Ca_2P_2O_7 \cdot 2H_2O]$  (CPPD) crystals (chondrocalcinosis, pseudogout, pyrophosphate arthropathy) and arthropathy induced by hydroxyapatite  $[Ca_5(PO_4)_3(OH)]$  (HA) crystals (apatite rheumatism, hydroxyapatite arthritis, calcifying tenosynovitis, Milwaukee syndrome, calcific tendinitis, calcific periarthritis) are regarded as distinct clinical entities [4-14].

The solubility of MSU, CPPD and HA crystals in conventional fixatives (aqueous formaldehyde solution),

**Table 1:** Characteristics of most common crystals and foreign bodies in synovial fluid or synovium\*.

Crystal [Chemical formule]	Breaking direction (Elongation)	Breaking intensity	Shape	Size
Monosodium urate (MSU)- $[C_5H_4N_4O_3]$ - Figure 2	negative	intensive	needle, rod, sperule	Submicroscopic -40 $\mu m$ 5-25 $\mu m$
Calcium pyrophosphate dihydrate (CPPD) $[Ca_2P_2O_7 \cdot 2H_2O]$ - Figure 3	positive	strong	rod, rhomboid	< 40 $\mu m$
Calcium hydroxyapatite - HA $[Ca_5(PO_4)_3(OH)]$ , $[Ca_{10}(PO_4)_6(OH)_2]$ or $[Ca_5(PO_4)_3OH \cdot 2H_2O]$ - Figure 4	positive	weak	rod, clusters: shiny coins	individual crystals: submicroscopic [1] 50-500 nm [2] clusters of crystals: 1-5 $\mu m$ [2] 1.9-15.6 $\mu m$ [3]
Octocalcium phosphate- $[Ca_8H_2(PO_4)_6 \cdot 5H_2O]$	ND	ND	ND	ND
Tricalcium phosphate- $[Ca_3(PO_4)_2]$ (whitlockite)	ND	ND	ND	ND
Dicalcium phosphate dehydrate $[Ca_2(PO_4)_2 \cdot 2H_2O]$	ND	ND	ND	ND
Calcium hydrogen phosphate dihydrate- $[CaH(PO_4) \cdot 2H_2O]$ (orthophosphate, brushite)	positive	moderate	rod	1-2 $\mu m$
Calcium oxalate $[CaC_2O_4 \cdot H_2O]$	positive	variable	tetrahedron, rod	1-2 $\mu m$
Cholesterol- $[C_{27}H_{46}O]$ - Figure 5	negative and/or positive	variable	rhomboidal, notched, needle-shaped cloven -separate or clusters	5-40 $\mu m$ [3]
Liquid lipid crystals- Figure 5	Maltese cross, positive	variable	spherules	0.5-30 $\mu m$ [3]
Lithium heparin	positive	weak	polymorphous	2-5 $\mu m$
Corticosteroid	variable	mostly strong	polymorphous	1-40 $\mu m$
Talc	Maltese cross, negative	strong	ovoid	1-40 $\mu m$
Glass fiber	positive	strong	orbed-oval	variable
Surgical sutures	negative	strong	clusters	variable
Methylmetacrylate		intensive	fragments	variable
Metallosis (swarf)	none	none	spotty deposits	variable
Hemosiderin crystals	Maltese cross, positive	weak	groups	5-40 $\mu m$
Osmium	none	none	spotty deposits	variable
Ochronosis (artifact) colored refractile collagen fragments	positive	variable	fragments	variable

**Remark to Table 1:** \*Modified from Gatter and Schumacher [3] and from Gardner and McClure [4].

ND- no data; "the terminology of hydroxyapatite is not uniform in the pertinent literature; the formula of HA is:  $[Ca_5(PO_4)_3(OH)]$  or  $[Ca_{10}(PO_4)_6(OH)_2]$ .

**Table 2:** Sex, average age (range) of patients with gout, chondrocalcinosis and apatite rheumatism.

Clinical diagnosis	Number of patients	Average age in years at biopsy	Range (in years)
Gout	47	52.59	85-36
Female	6	57.67	62-51
Male	41	52.17	85-36
Chondrocalcinosis	16	61.86	81-39
Female	15	61.00	81-39
Male	1	73.00	-
Apatite rheumatism	4	71.33	79-66
Female	3	74.00	79-69
Male	1	66.00	-

in alcohol, acetone, and xylene or in solutions of dyes vary. The crystals in tissues may dissolve during fixation in aqueous formaldehyde solution, embedding in paraffin or during staining [15,16]. Only those minerals or crystals can be detected microscopically by staining or histochemical reactions which remain in tissue sections after fixation, paraffin embedding and staining [17-21]. The probability of identification of crystals is much higher in unstained sections viewed under polarized light than in traditionally stained ones [22-25,26].

The aim of this study was to compare the “non-staining” technique according to Bély and Apáthy (2013) [22] with worldwide accepted stains and histochemical methods such as hematoxylin-eosin (H-E) staining, Gömöri’s methenamine silver method, Schultz staining, Alizarin red S staining, and von Kossa’s reaction [17-21] in tissue samples of patients with clinically diagnosed gout, chondrocalcinosis and apatite rheumatism in order to demonstrate the effectivity of crystal detection with these standard methods in comparison with non-staining technique [22].

## Patients and Methods

One hundred and five (105) tissue samples of 47 patients with clinically diagnosed gout, 25 tissue samples of 16 patients with clinically diagnosed chondrocalcinosis, and 19 tissue samples of 4 patients with clinically diagnosed apatite rheumatism were studied. Demographics are summarized in Table 2.

The biopsy material (tissue samples, surgical specimens) was varied: articular and periarticular soft tissues of different joints (elbow, knee, carpal synovium, subcutaneous nodules etc.); analysis of clinical relationships, localization, symptoms, radiological signs etc., were not considered. The tissue blocks were fixed in an 8% aqueous solution of formaldehyde [CH<sub>2</sub>(OH)<sub>2</sub>] at pH 7.6 for > 24 hours at room temperature (20 °C) and embedded in paraffin. Tissue samples of gout fixed in alcohol (in clinically recognized cases) were excluded from this study, in order to compare the results under the same circumstances.

Using Bély and Apáthy’s “non-staining” technique, the fixation of tissue blocks in 8% aqueous solution of formaldehyde at pH 7.6 for > 24 hours at room temperature (20 °C) and embedding in paraffin were the same

as with the standard stainings and reactions. Unstained tissue sections were deparaffinized, mounted and cover slipped with Canada balsam.

Serial sections (5 micron thin) were stained: in case of gout with H-E [20], according to Gömöri [18,20], and Schultz [17], and in case of chondrocalcinosis, and apatite rheumatism with H-E [20], Alizarin red S [19,21], and von Kossa’s reaction [17,21]. The results with these standard stainings and reactions were compared in serial sections with the unstained ones [22,25].

The standard and unstained sections were examined with a professional polarizing light microscope (Olympus BX51). In selected cases the nature of crystals was confirmed by a JEM 100CX electron microscope and electron diffraction as well (Figure 1a, Figure 1b, Figure 1c and Figure 1d).

## Results

The average age of patients with gout was significantly lower than the average age of patients with chondrocalcinosis ( $p < 0.050$ ). There was no significant difference between the average age of patients with chondrocalcinosis and with apatite rheumatism ( $p < 0.129$ ).

### Prevalence of MSU, CPPD, HA and cholesterol crystals or crystal aggregates in tissue samples with standard stainings and reactions (H-E, Gömöri, Schultz, Alizarin red S, and von Kossa) compared with Bély and Apáthy’s non-staining technique

In sections stained with H-E: MSU crystals were present in 24 (22.86% of 105) tissue samples of 16 (34.04% of 47) patients; CPPD in 11 (44.00% of 25) tissue samples of 8 (50.00% of 16) patients; HA crystals were not detected. In sections with Gömöri’s methenamine silver method: MSU was present in 59 (56.19% of 105) tissue samples of 25 (34.19% of 47) patients; CPPD or HA crystals were not detected. In sections stained according to Schultz: MSU was present in 66 (62.86% of 105) tissue samples of 27 (57.45% of 47) patients; CPPD or HA crystals were not detected. CPPD crystals were detected in sections stained with Alizarin Red S in 7 (29.17% of 24) tissue samples of 4 (25.00% of 16) patients; with von Kossa reaction in 2 (8.33% of 24) tissue samples of 2 (12.50% of 16) patients; with these methods HA crystals were not detected.





**Figure 1:** a) Urate crystals, surface electron micrograph, x1600; b) Urate crystals, transmission electron micrograph, x6000; c) CPPD crystals, surface electron micrograph, x10000; d) Hydroxy apatite crystals, surface electron micrograph, x50000; e) Cholesterol crystals, surface electron micrograph, x1300, Original magnifications correspond to the 600 × 900 mm negative. The printed size may be different; therefore, it is necessary to indicate the original magnifications corresponding to a fixed size (in case of electron micrographs this is the 6 × 9 cm analogue negative).

In contrast with these classic stains and reactions Bély and Apáthy's non-staining technic was more effective: MSU was demonstrated in 83 (79.05% of 105) tissue samples of 37 (78.72% of 47) patients; CPPD in 15 (60.00% of 25) tissue samples of 10 (62.50% of 16) patients. HA crystals were detected exclusively with this method: in all tissue samples (in 19 of 19; 100.0%) of all patients (in 4 of 4; 100.0%).

The prevalence of MSU, CPPD and HA crystals in tissue samples (Ts) of patients (Pts) with gout, chondrocalcinosis

and hydroxyapatite arthritis (in case of standard stains and reaction in comparison with Bély and Apáthy's "non-staining" technique) is summarized in [Table 3](#).

#### Detection of monosodium salt of uric acid [ $C_5H_4N_4O_3$ ] (MSU) crystals

Comparing the classical staining methods and histochemical reactions, there was a significant difference between their effectivity (sensitivity). The Gömöri or Schultz stains were more effective in detection of MSU

**Table 3:** The prevalence of MSU, CPPD, HA crystals or crystal aggregates in tissue samples of patients with gout, chondrocalcinosis or with apatite rheumatism.

Presence of crystals (under polarized light)	MSU		CPPD		HA	
	Pts-n	Ts-n	Pts-n	Ts-n*	Pts-n	Ts-n
	47 (%)	105 (%)	16 (%)	25 (%)	4 (%)	19 (%)
H-E [20]	16 (34.04)	24 (22.86)	8 (50.0)	11 (44.00)	0 (0.0)	0 (0.0)
Gömöri [18,20]	25 (53.19)	59 (56.19)	NA	NA	NA	NA
Schultz [17]	27 (57.45)	66 (62.86)	0 (0.0)	0 (0.0)	0 (0.0)	0 (0.0)
Alizarin red S [19,21]	NA	NA	4 (25.0)	7 of 24* (29.17)	0 (0.0)	0 (0.0)
von Kossa [17,21]	NA	NA	2 (12.5)	2 of 24* (8.33)	0 (0.0)	0 (0.0)
Bély and Apáthy [22,25]	37 (78.72)	83 (79.05)	10 (62.5)	15 (60.00)	4 (100.0)	19 (100.0)

**Remark to Table 3:** Only the presence of crystals was registered in Pts and Ts (yes or no); the amount of crystal deposits was not evaluated.

Pts-Patients; Ts-Tissue samples.

All tissue samples were fixed in an 8% aqueous solution of formaldehyde at pH 7.6 for > 24 hours at room temperature (20 °C) and embedded in paraffin.

NA- Not Analyzed.

Gouty tophi were not analyzed with Alizarin red S staining or von Kossa's reaction. Tissue samples with chondrocalcinosis or apatite rheumatism were not evaluated with Gömöri's methenamine silver method, because CPPD and HA crystals do not stain with this method [18,20]. Schultz's stain is specific for MSU (monosodium salt of uric acid), uric acid and cholesterol, therefore all tissue samples with gout, chondrocalcinosis and apatite rheumatism were analyzed for cholesterol with Schultz's stain [17].

\*Some tissue sections were lost during histological processing or deposits were not present in deeper sections of the tissue blocks.

**Table 4:** The statistical correlations ("p" values of significance) are summarized.

Detection of MSU according to	Gömöri [18,20]		Schultz [17]		Bély& Apáthy [22,25]	
Level of significance p < 0.05	Pts - n = 47	Ts - n = 105	Pts - n = 47	Ts - n = 105	Pts - n = 47	Ts - n = 105
H-E [20]	$\chi^2 = 18.592$ p < 0.0000	$\chi^2 = 22.004$ p < 0.0000	$\chi^2 = 4.023$ p < 0.0448	$\chi^2 = 7.614$ p < 0.0057	$\chi^2 = 4.717$ p < 0.0289	$\chi^2 = 6.687$ p < 0.0097
Gömöri [18,20]			$\chi^2 = 8.532$ p < 0.0034	$\chi^2 = 36.999$ p < 0.0000	$\chi^2 = 11.848$ p < 0.0005	$\chi^2 = 32.867$ p < 0.0000
Schultz [17]					$\chi^2 = 0.280$ p < 0.596 - NS	$\chi^2 = 15.849$ p < 0.0000

**Remark to Table 4:** Pts - Patients; Ts - Tissue samples.

**Table 5:** The statistical correlations ("p" values of significance) are summarized.

Detection of CPPD according to	Alizarin red S [19,25]		von Kossa [17,25]		Bély& Apáthy [22,25]	
Level of significance p < 0.05	Pts - n = 47	Ts - n = 105	Pts - n = 47	Ts - n = 105	Pts - n = 47	Ts - n = 105
H-E [20]	$\chi^2 = 7.921$ p < 0.0048	$\chi^2 = 8.8020$ p < 0.0030	$\chi^2 = 0.571$ p < 0.4496 - NS	$\chi^2 = 0.747$ p < 0.3872 - NS	$\chi^2 = 1.422$ p < 0.2330 - NS	$\chi^2 = 3.885$ p < 0.0486
Alizarin red S [19,21]			$\chi^2 = 3.047$ p < 0.0808 - NS	$\chi^2 = 2.218$ p < 0.1363 - NS	$\chi^2 = 1.422$ p < 0.2330 - NS	$\chi^2 = 3.885$ p < 0.0486
von Kossa [17,21]					$\chi^2 = 0.1523$ p < 0.696 - NS	$\chi^2 = 0.1454$ p < 0.702 - NS

**Remark to Table 5:** Pts - Patients; Ts - Tissue samples.

than with H-E, and the non-staining technique of Bély and Apáthy's was much more sensitive than all of these (Table 4). The differences between these methods, regarding the effectivity and sensitivity, were significant, except for the number of patients. Though more patients were positive for urate crystals with the none staining technique than with Schultz's stain, but this difference was statistically not significant. The statistical correlations ("p" values of significance) are summarized in Table 4, comparing tissue samples and involved patients with gout with different stains and techniques.

### Detection of calcium pyrophosphate dihydrate [ $\text{Ca}_2\text{P}_2\text{O}_7 \cdot 2\text{H}_2\text{O}$ ] (CPPD) crystals

CPPD crystals were not detected in combination with MSU crystals in our patient cohort's. The HE staining was more effective in detection of CPPD crystals than Alizarin red S staining or von Kossa reaction, and Bély and Apáthy's non-staining technique detected many more CPPD crystals than HE staining (Table 5). Using these methods there was a difference in the number of detected crystals, but regarding the effectivity (sensitivity)



ity) of these methods these differences were not significant statistically in most cases (Table 5). The statistical correlations ("p" values of significance) are summarized in Table 5, comparing tissue samples and involved patients with chondrocalcinosis with different stains and techniques.

### Detection of hydroxyapatite [ $\text{Ca}_5(\text{PO}_4)_3(\text{OH})$ ] (HA) crystals

Clusters of HA crystals and aggregates were detected only in unstained sections according to Bély and Apáthy in combination with more or less CPPD crystals together (significance was not calculated; there were no comparable values). Clusters of HA crystals and aggregates of

clusters were not detected in combination with MSU crystals.

### Detection of cholesterol [ $\text{C}_{27}\text{H}_{46}\text{O}$ ] crystals

Cholesterol [ $\text{C}_{27}\text{H}_{46}\text{O}$ ] crystals were present only in tissue sections stained according to Schultz, and in unstained sections according to Bély and Apáthy; cholesterol crystals were not detected with H-E, Gömöri, and Alizarin Red S staining or with von Kossa's reaction. In tissue sections stained according to Schultz, cholesterol was detected in case of gout in 10 (21.27%) of 47 patients (with or without with MSU) and in case of chondrocalcinosis or apatite rheumatism, in 14 (77.77%) of 18 patients without CPPD or HA crystals (CPPD or HA crystals

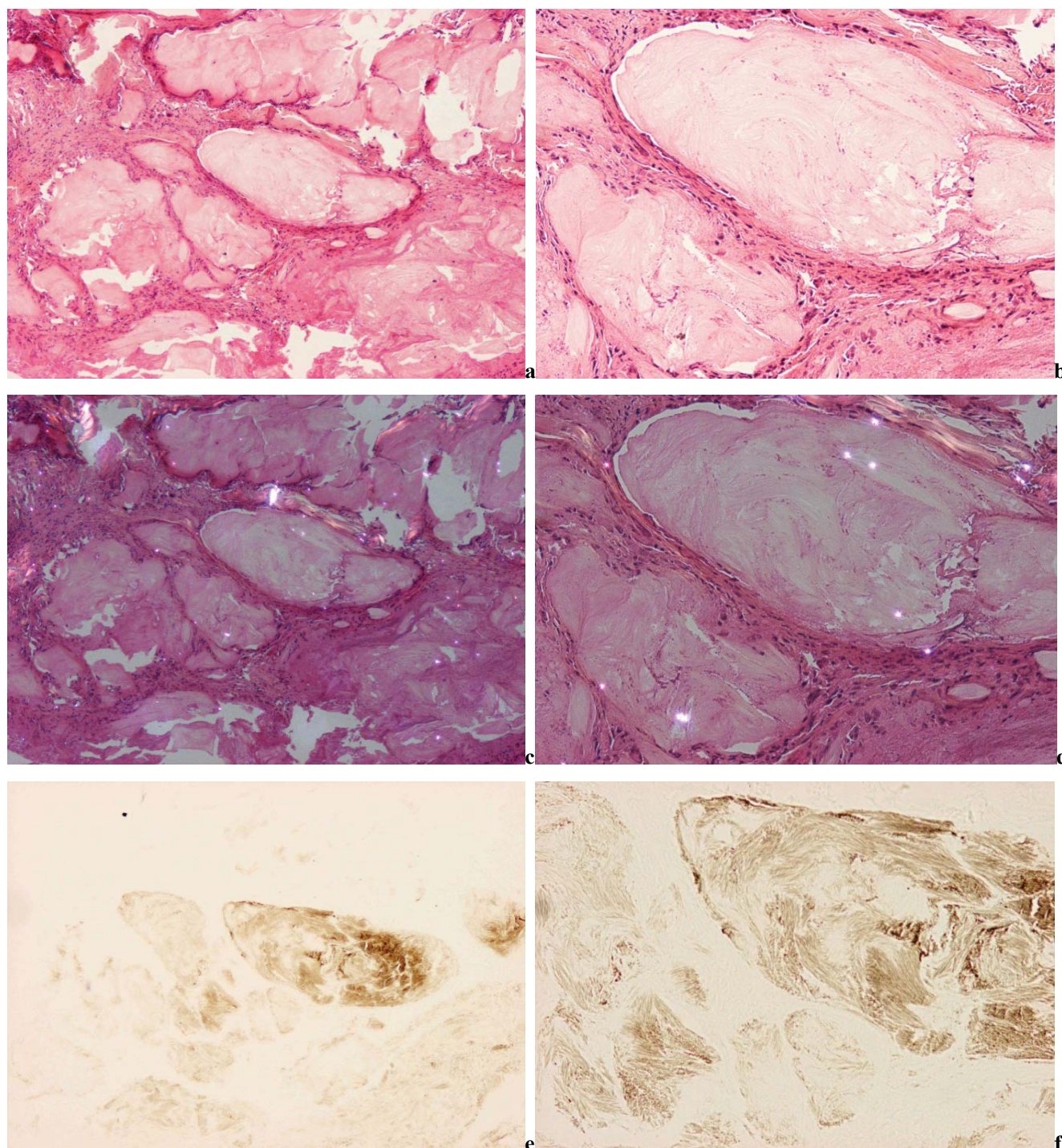



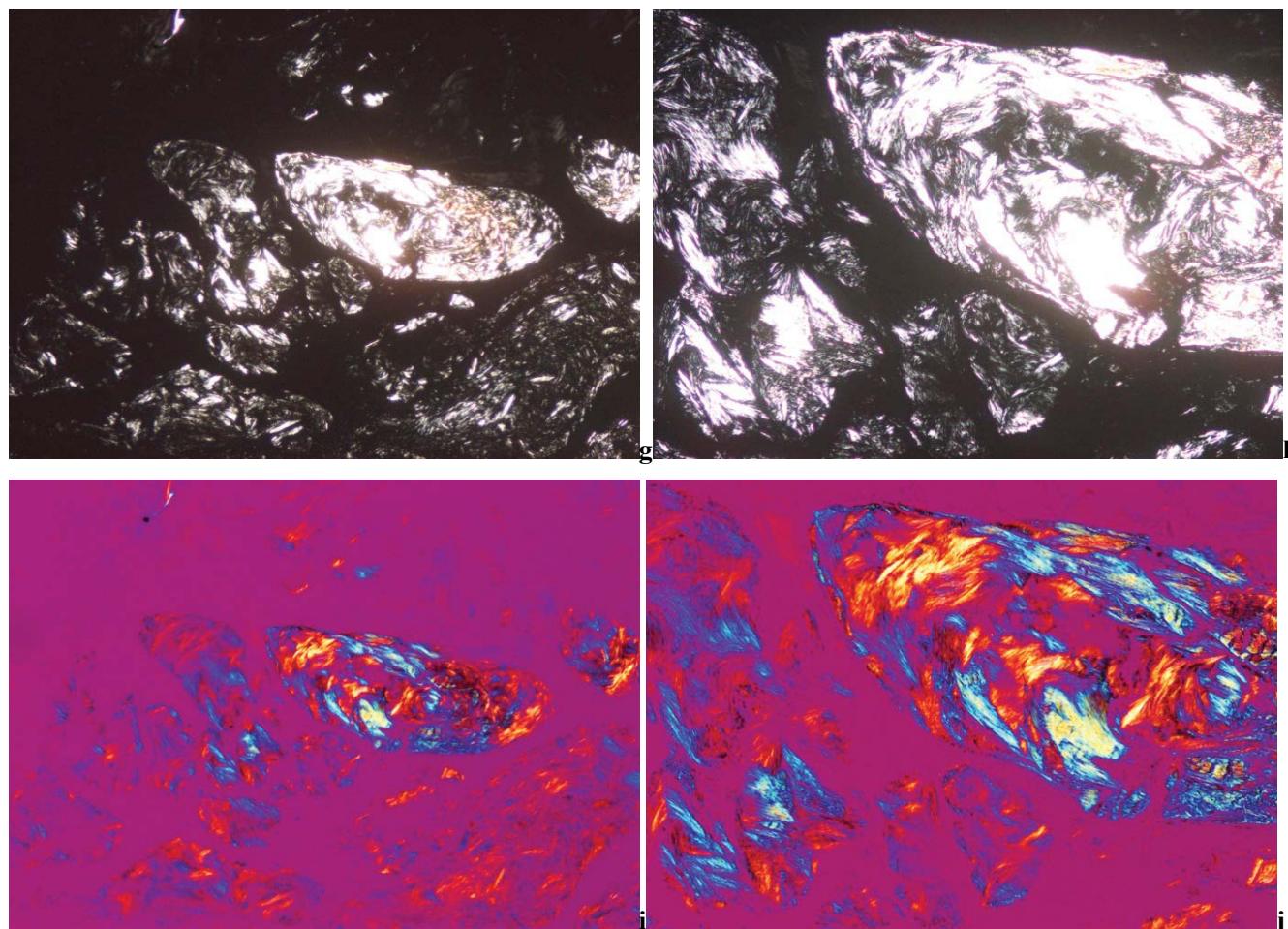

**Figure 2:** Gouty arthritis (tophaceous gout), monosodium salt of uric acid [ $C_5H_4N_4O_3$ ] (MSU) crystal deposits, viewed with the light microscope and under polarized light, respectively.

(a) H-E, viewed with the light microscope, x40; (b) same as (a) x100; (c) H-E, viewed under polarized light, same as (a) x40; (d) same as (c) x100 MSU crystals dissolved in 8% formaldehyde fixed specimens, and hematoxylin-eosin stained sections MSU crystals are not present (birefringent fragments are artefacts of remained paraffin debris); (e) Unstained section, with the light microscope, same field as (a) x40; (f) same as (e) x100 MSU crystals of swart natural colour are retained in unstained sections, and are arranged in characteristic bundles; (g) Unstained section, viewed under polarized light, same field as (a) x40; (h) same as (g) x100 MSU crystals are demonstrable in 8% formaldehyde water solution fixed specimens in unstained sections. MSU crystals with intensive birefringence are arranged in characteristic bundles; (i) Unstained section, Red I compensator, viewed under polarized light, same field as (a) x40; (j) same as (i) x100 MSU crystals show a strong negative birefringence with Rot I. compensator.

do not stain according to Schultz). In unstained tissue section according to Bély and Apáthy, cholesterol was present with variable prevalence in the entire patient group, but exact analysis was not possible in patients with the clinical diagnosis of gout or chondrocalcinosis, because of large amounts of MSU or CPPD crystals. [Figures 2](#), [Figure 3](#) and [Figure 4](#) demonstrate the presence of MSU, CPPD and HA crystals with traditional staining and reaction in comparison with the non-staining technique. The cholesterol crystals are demonstrated with Schultz staining ([Figure 5](#)) in comparison with non-staining technique ([Figure 5](#)). (The original magnification corresponds to the  $24 \times 36$  mm transparency slide; the correct height: width ratio is 2:3). Cholesterol [ $C_{27}H_{46}O$ ] and lipid crystals stained according to Schultz and viewed under polarized light. The cholesterol [ $C_{27}H_{46}O$ ] and lipid crystals were associated in this patient with HA and CPPD crystals. The HA and CPPD crystals are not visible

in tissue sections stained according to Schultz.

## Discussion

The histological diagnosis of metabolic disorders is based on the presence crystals in tissue sections with or without non-crystalline (amorphous), calcium phosphate and/or carbonate containing mineral deposits. There is a difference in the shape, size, intensity of birefringence, and optical breaking direction of MSU, CPPD, HA and cholesterol crystals. The solubility of these crystals in conventional fixatives (aqueous formaldehyde solution), in alcohol, acetone, and xylene or in solutions of dyes is also different. The crystals in tissues may dissolve during fixation in aqueous formaldehyde solution (formalin), embedding in paraffin or during staining.

In clinically known or suspected cases of gout the surgical tissue specimens should be fixed in absolute ethyl alcohol, because urate crystals are soluble in 8% form-



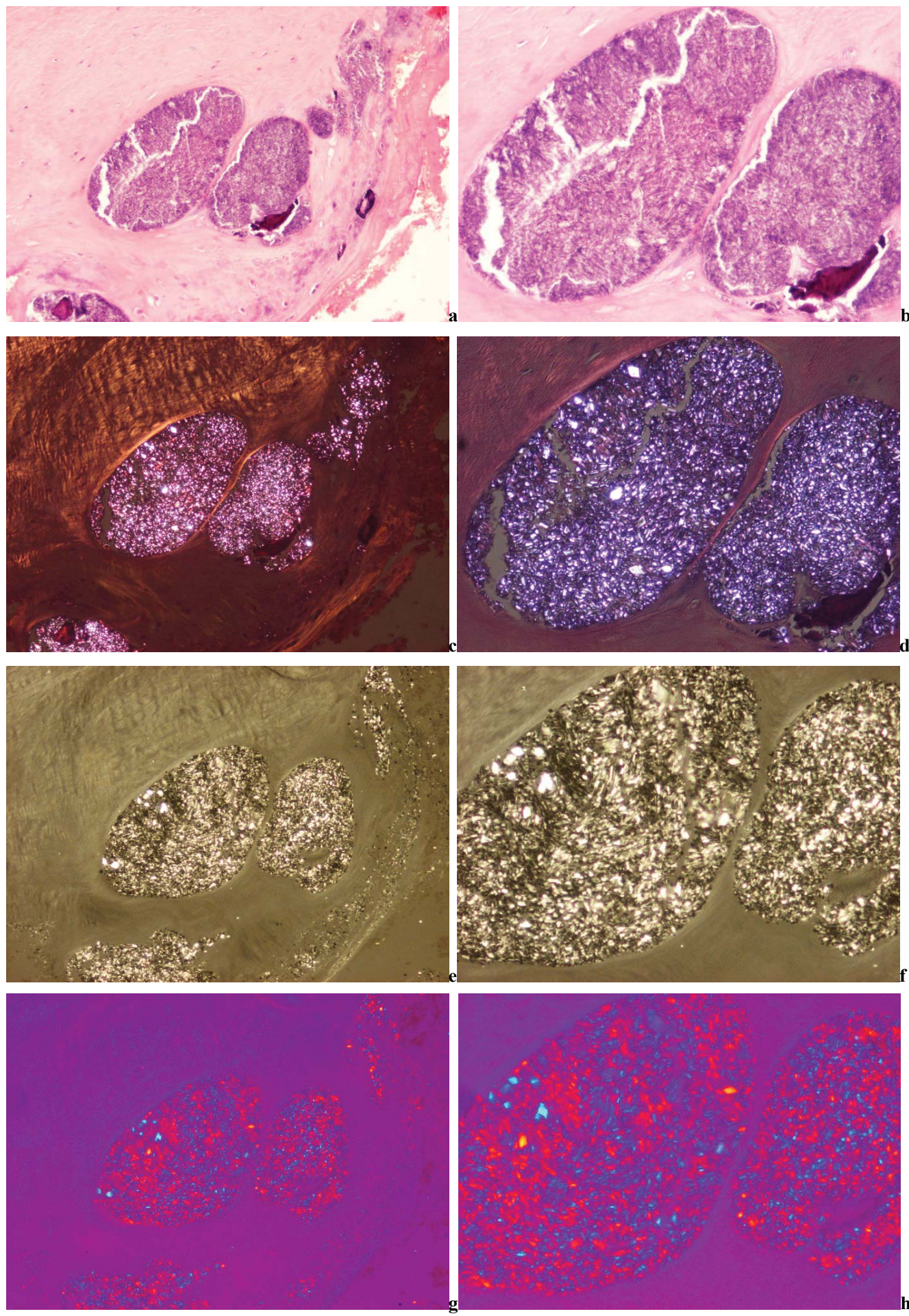



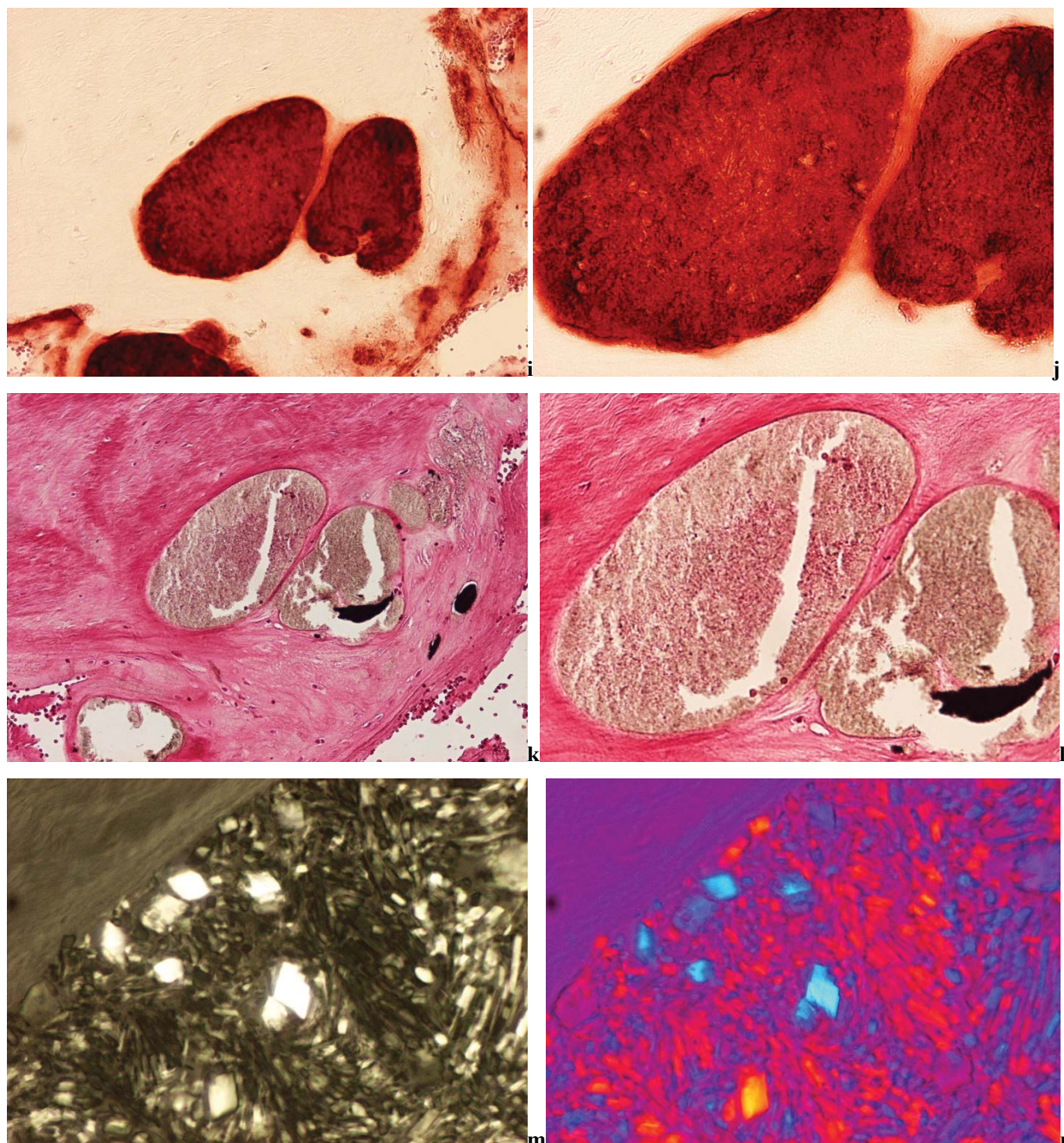

**Figure 3:** Chondrocalcinosis (pseudogout, pyrophosphate arthropathy, calcium pyrophosphate dihydrate [ $\text{Ca}_2\text{P}_2\text{O}_7 \cdot 2\text{H}_2\text{O}$ ] (CPPD) crystal induced arthropathy), viewed with the light microscope and under polarized light, respectively.

(a) H-E viewed with the light microscope x100; (b) same as (a) x200

CPPD crystals and crystal fragments are accompanied by amorphous calcium phosphate, or calcium carbonate deposits of blue-violet colour; (c) H-E, viewed under polarized light, same as (a) x100; (d) same as (c) x200; (e) Unstained section, viewed under polarized light, same field as (a) x100; (f) same as (e) x200; (g) Unstained section, Red I compensator, viewed under polarized light, same field as (a) x100; (h) same as (g) x200

Under polarized light CPPD crystals show positive birefringence (parallel to the long axis of the crystals analogous to the birefringence of collagen fibers, see: [Figure 3c](#) and [Figure 3g](#)).

(i) Alizarin red S, viewed with the light microscope, same as (a) x100; (j) same as (c) x200

Non-crystalline calcium containing mineral deposits are staining with calcium specific Alizarin red S. Alizarin red S does not stain the CPPD crystals, and the masses of amorphous calcium phosphate and carbonate may mask the crystals, with no detectable birefringence; (k) von Kossa's reaction, viewed with the light microscope, same as (a) x100; (l) same as (c) x200

Non-crystalline phosphate or carbonate containing mineral deposits show a positive reaction according to von Kossa. The CPPD crystals are negative with von Kossa's reaction, and the masses of amorphous calcium phosphate and carbonate may mask the crystals, with no detectable birefringence.

(m) Intact CPPD crystals and fragments, unstained section, viewed under polarized light, same field as (e-f) x600

The intact CPPD crystals have a rhomboid shape, they range in size is from 5 to 40µm and show a strong birefringence; (n) Unstained section, Red I compensator, viewed under polarized light, same field as (g-h and m) x600

Axis parallel direction of birefringence of CPPD crystals is positive.



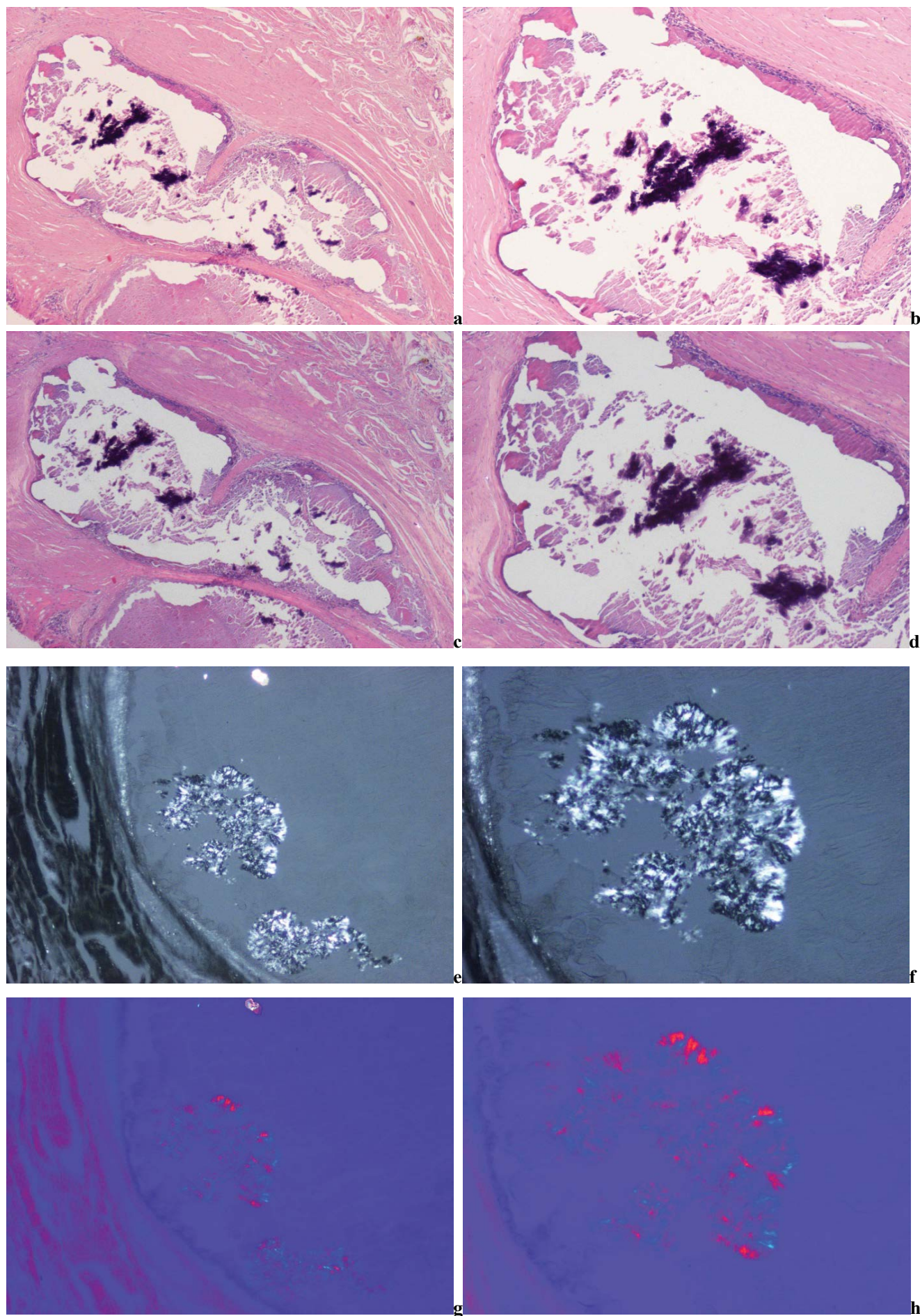



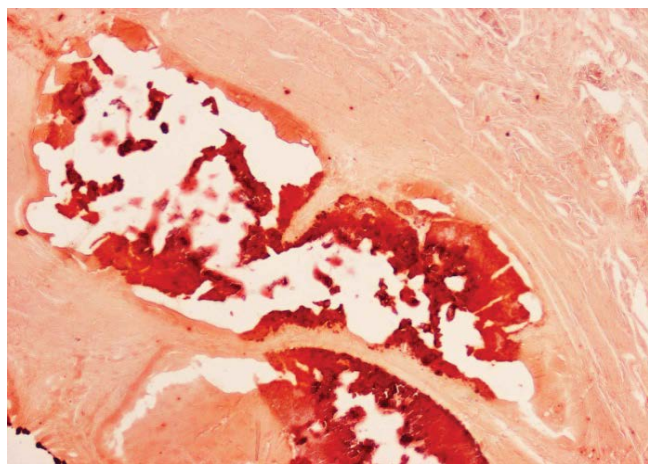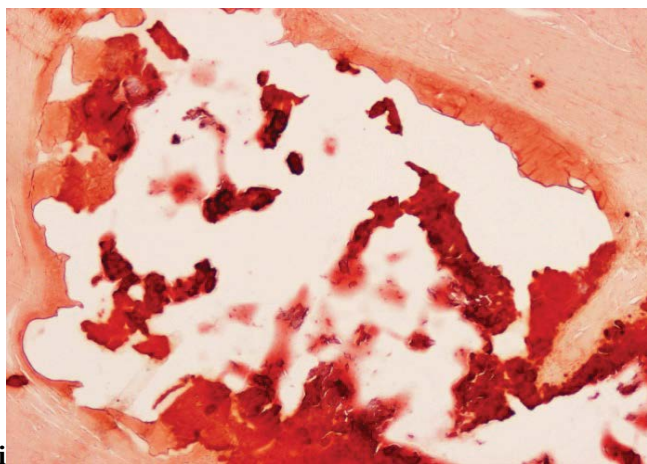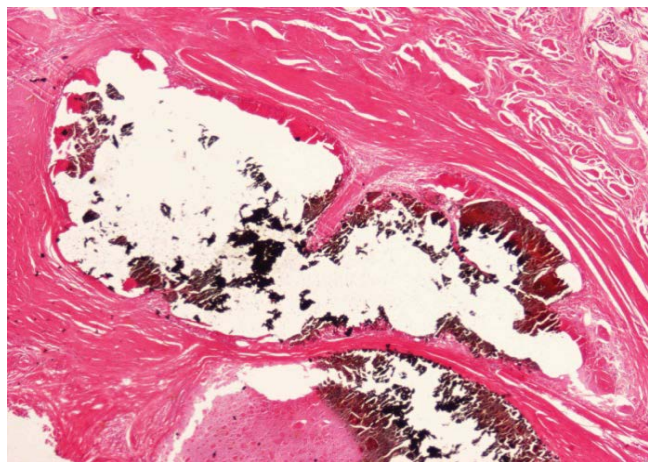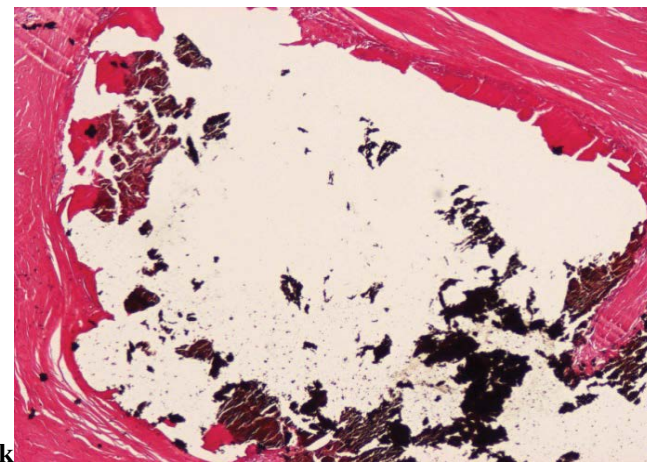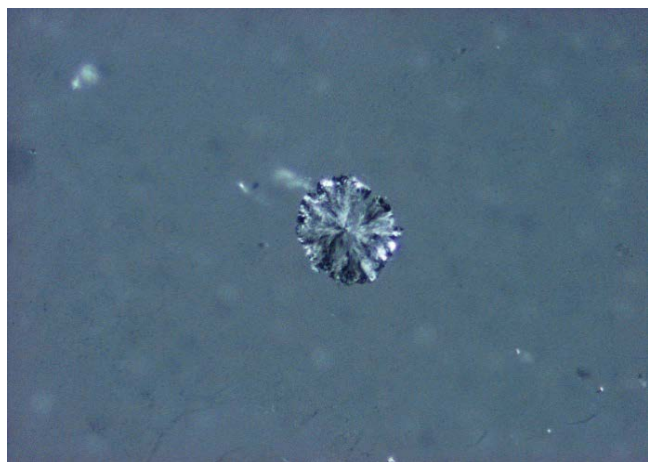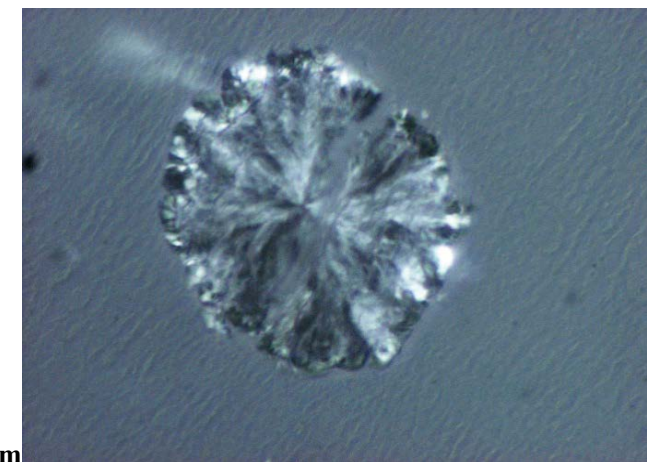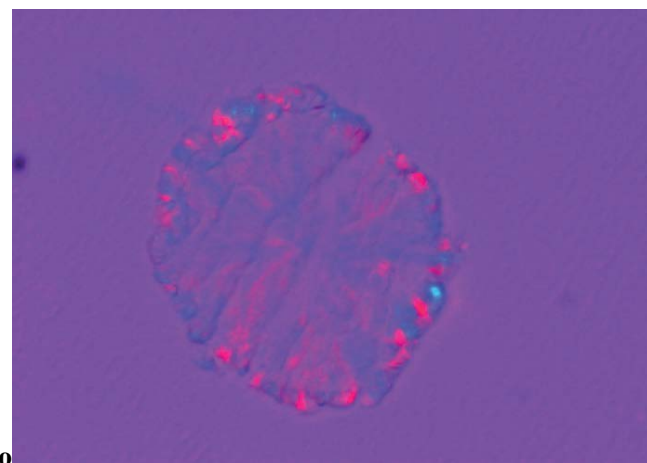

**Figure 4:** Hydroxyapatite arthropathy (Milwaukee syndrome, apatite rheumatism) induced by hydroxyapatite [ $\text{Ca}_5(\text{PO}_4)_3(\text{OH})$ ] (HA) crystals (crystal clusters and aggregates of clusters) in association with a few CPPD crystals, viewed with the light microscope and under polarized light, respectively.

(a) H-E viewed with the light microscope x20; (b) same as (a) x40

The HA (and CPPD) crystals are accompanied by amorphous calcium phosphate, or calcium carbonate deposits of blue-violet colour. The absence of an inflammatory reaction is characteristic [27].

(c) H-E viewed under polarized light, same as (a) x20; (d) same as (c) x40

In traditionally fixed tissue specimens the HA crystals (crystal clusters and aggregates of clusters) dissolved and are not demonstrable (the sporadic CPPD crystals or fragments are also not visible).

(e) Unstained section viewed under polarized light, same field as (a) x100; (f) same as (e) x200

The individual HA crystals are small, 50-500 nm, rod-shaped and are arranged typically in 1-5  $\mu\text{m}$  spheroid microaggregates, which are not in visible (detectable) range with polarizing microscopy [2]. The Figures m-p demonstrate crystal clusters and aggregates of clusters of 6.5 and 20 mm size, which may appear under plain light microscopy, but according to Forster, et al. [28] without birefringence. Using a professional polarizing microscope with high brightness, the clusters show of a weak birefringence. Under polarized light the direction of birefringence is positive according to the long axis of HA crystals, like that of collagen fibers.

The HA crystal clusters (microaggregates) and aggregates of clusters are associated sporadically with much larger and partially fragmented CPPD crystals. The CPPD crystals are less soluble in comparison with HA crystals or crystal aggregates. The birefringence of CPPD crystals is stronger than that of HA crystals or crystal aggregates. The masses of amorphous calcium phosphate and carbonate may mask the crystals, with no detectable birefringence, even in synovial fluid "identifying individual calcium hydroxyapatite crystals can be elusive" [28].

(g) Unstained section, Rot I compensator, viewed under polarized light, same field as (a and e) x100, (h) same as (g) x200.

Under polarized light HA and CPPD crystals show positive birefringence parallel to the long axis of the crystals, but the intensity of birefringence of HA is much weaker than that of CPPD crystals.

(i) Alizarin red S, viewed with the light microscope, same as (a) x20, (j) same as (i) x40

Massive non-crystalline (amorphous), calcium containing mineral deposits are staining with calcium specific Alizarin red S [19-21]. Alizarin Red S stain is considered by several authors as a non-specific but effective and sensitive screen method for HA crystals or crystal aggregates [3,28-31]. Alizarin red S does not stain the HA or CPPD crystals [19-21], but the masses of amorphous calcium phosphate and carbonate may mask the crystals, with no detectable birefringence [3,28-31].

(k) von Kossa's reaction, viewed with the light microscope, same as (a) x20, (l) same as (c) x40,

Non-crystalline (amorphous) phosphates or carbonate containing mineral deposits show positive reaction according to von Kossa [17-21]. The HA or CPPD crystals are negative with von Kossa's reaction, but the masses of amorphous calcium phosphate and carbonate may mask the crystals, with no detectable birefringence.

(m) Unstained section viewed under polarized light, same field as (e) x200, (n) same as (m) x600

The 50-500 nm small, rod-shaped individual HA crystals are arranged typically in 1-5  $\mu\text{m}$  spheroid clusters (microaggregates) and larger aggregates of clusters [28], sporadically associated with fragmented CPPD crystals. The CPPD crystals are larger, have a rhomboid shape, and show a strong birefringence in comparison with HA.

(o) Unstained section, Red I compensator, viewed under polarized light, same field as (m) x200, (p) same as (o) x600

Axis parallel direction of birefringence of HA (and CPPD) crystals are positive.

aldehyde solution [17,18,20,21]. To quote McManus and Mowry "since urates are slightly soluble in water, alcohol fixation is preferable" [21], but we found that in gout most urate crystals dissolve during the hematoxylin-eosin staining procedure [15,16,32-34]. In present study the alcohol fixed cases of gout were excluded, in order to compare the traditional staining and reaction with Bély and Apáthy's non-staining technique under the same circumstances.

CCPD crystals are less soluble than urate and are likely to be detected in traditionally processed tissue sections. The small and soluble HA or the highly soluble cholesterol crystals are not detected in traditionally fixed, embedded and stained tissue samples. In case of cholesterol deposition, the absence of crystals and characteristic empty spaces accompanied by a typical inflammatory reaction of macrophages and multinucleated giant cells are a reminder of the dissolved crystal deposits.

Our results indicate that the very simple "not-staining" technique is a most effective method to demonstrate crystal deposits in tissue samples [15,16,22,25]. Theoretically the largest amounts of crystals may be best preserved in unstained frozen sections. Indeed, large amounts of cholesterol or fatty acid crystals may be visualized in frozen sections under polarized light [35]. The frozen sections are not suggested for diagnosis of metabolic disorders in everyday practice, because large amounts of cholesterol crystals may conceal other crystals.

A disadvantage of unstained sections is that parallel (serial) tissue sections have to be stained traditionally, since detailed histology cannot be studied adequately in unstained sections with the light microscope or under polarized light. Another disadvantage (or advantage) is that in unstained sections other crystals can be found which differ in shape, size, arrangement or quality of birefringence from the well-known crystals, and their



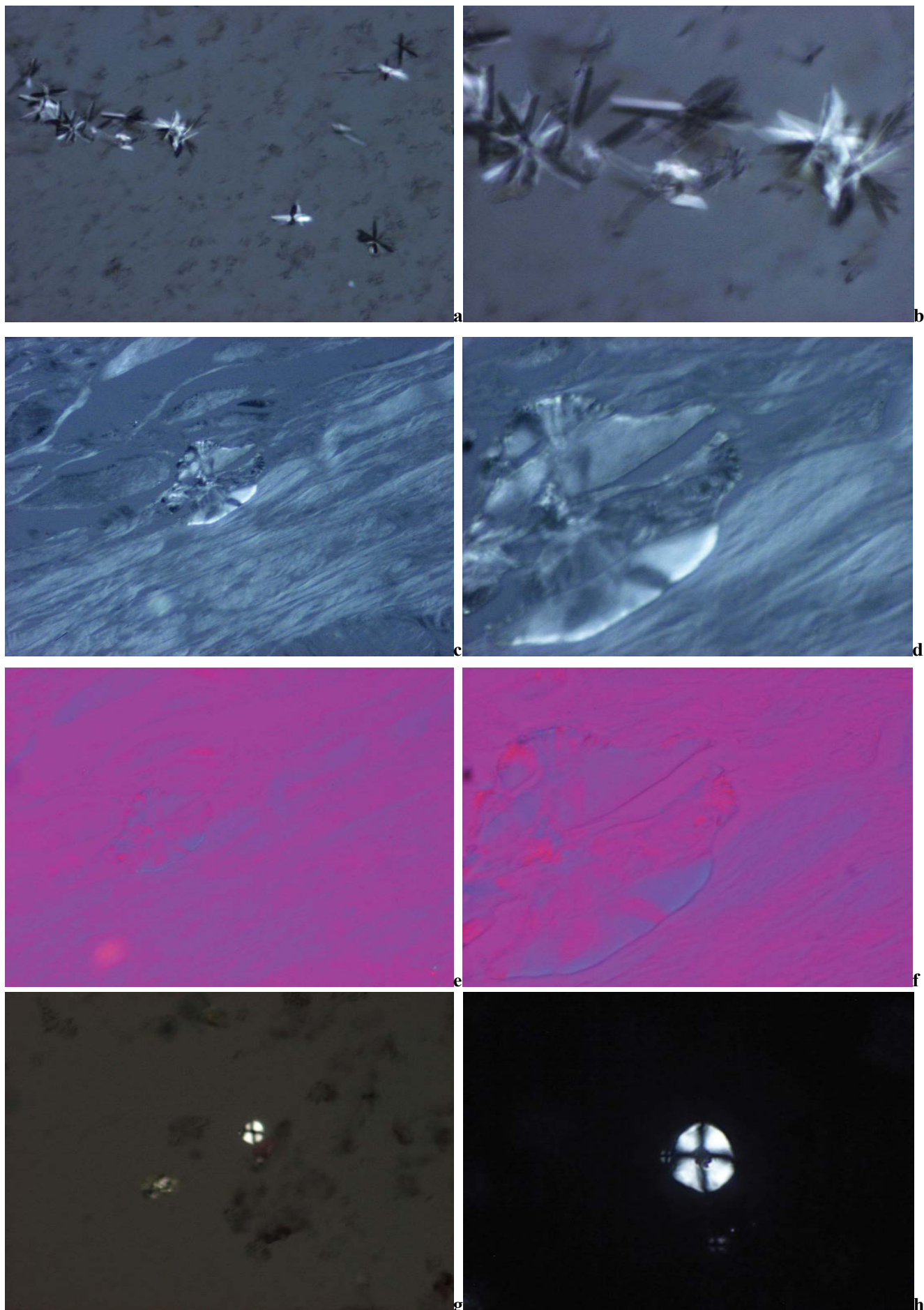

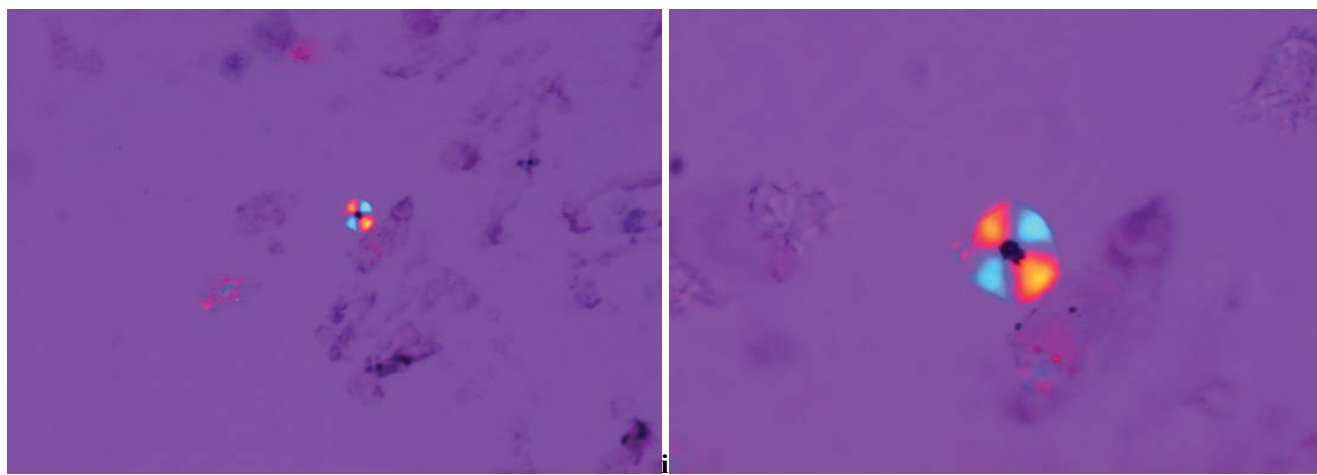

**Figure 5:** Same tissue samples of a patient with clinical diagnosis of apatite rheumatism demonstrated on Figure 4a-n, stained according to Schultz or Bély and Apáthy's non-staining technique.

Cholesterol [ $C_{27}H_{46}O$ ] and lipid crystals stained according to Schultz and viewed under polarized light. The cholesterol [ $C_{27}H_{46}O$ ] and lipid crystals were associated in this patient with HA and CPPD crystals. The HA and CPPD crystals are not visible in tissue sections stained according to Schultz. The size of cholesterol crystals is 5-40  $\mu m$  [3], rhomboidal, notched, needle-shaped cloven and are present as separate sheets or typically arranged in clusters. A "semi-liquid" appearance is also characteristic. The birefringence of cholesterol crystals is positive or negative; the needle-shaped or cloven crystal fragments rotating around the axis may show in the same position (direction) positive or negative birefringence. The lipid crystals are small 0.5-30  $\mu m$  spherules, with positive Maltese cross birefringence.

(a) Needle-shaped (0.5-30  $\mu m$ ) cholesterol crystals arranged in typical clusters. The birefringence in the same direction is negative (black) and positive (white), Schultz staining, viewed under polarized light x200; (b) same as (a) x600; (c) Cholesterol crystals with "semi-liquid" appearance, Bély and Apáthy's non-staining technique, viewed under polarized light x200; (d) same as (c) x600; (e) Cholesterol crystals with "semi-liquid" appearance. The birefringence is positive; analog like by agreement positive birefringence of collagen fibers. Bély and Apáthy's non-staining technique, Red I compensator, viewed under polarized light, same field as (c) x200; (f) same as (d and e) x600; (g) Lipid crystal spherules with intensive Maltese cross birefringence, Schultz staining, viewed under polarized light x200; (h) same as (g) x600; (i) Lipid crystal spherule with positive Maltese cross birefringence (in contrast to talc or starch, which have negative Maltese cross birefringence), Schultz staining, Red I compensator, viewed under polarized light, same field as (g) x200; (j) same as (h and i) x600.

identification would require further specific (electron microscopic, electron diffraction, etc.) studies.

Major textbooks of histochemistry discuss many techniques and staining methods to demonstrate preserved crystals and mineral deposits in tissue, but none mention the simplest method, namely viewing of unstained tissue sections with polarized light [17-21].

In his book Mohr demonstrated crystals in unstained tissue sections (independent of us) but does not mention the advantage of this method in comparison with traditional stainings [9]. According to our best knowledge a detailed analysis or comparative study of our non-staining technique and its comparison with traditional stainings and reactions has not been available in the literature.

In case of suspected metabolic or crystal induced disorders, we suggest analyzing the tissue samples with unstained tissue sections as well, supplemented with traditional stainings and reactions. Crystals remain detectable in unstained sections viewed under polarized light in the great majority of cases which appear negative with H-E staining [22-24,32-34].

## Conclusions

Bély and Apáthy's non-staining technique is a simple and sensitive method and may help in the microscopic demonstration and analysis of crystalline deposits.

The probability of identifying crystals is much higher in unstained sections viewed under polarized light than in haematoxylin-eosin stained ones. Textbooks of histologic methods and histochemistry do not mention this simple technique.

In case of clinically or histologically suspected metabolic or crystal induced diseases the analysis of tissue samples is suggested with unstained tissue sections as well, supplemented with the traditional hematoxylin-eosin staining. This approach may also be useful in other crystal deposition induced diseases or identification of foreign bodies and refractile artefacts.

## Disclosure/Conflict of Interest

There is no conflict of interest.

## Disclosure Statement

This work did not receive financial support from any source.

Authors contribution is equal.

The manuscript has been changed according to the required order of guidelines.

## References

- Swan A, Chapman B, Heap P, Seward H, Dieppe P (1994) Submicroscopic crystals in osteoarthritic synovial fluids.



- Ann Rheum Dis 53: 467-470.
2. Pay S, Terkeltaub R (2003) Calcium pyrophosphate dihydrate and hydroxyapatite crystal deposition in the joint: New developments relevant to the clinician. *Curr Rheumatol Rep* 5: 235-243.
  3. Gatter RA, Schumacher HR (1991) A practical handbook of joint synovial fluid analysis. (2<sup>nd</sup> edn), Lea and Febiger, Philadelphia, London, 46.
  4. Gardner DL, McClure J (1992) "Metabolic, nutritional and endocrine diseases of connective tissue". In: Gardner DL, Pathological basis of the connective tissue diseases. (1<sup>st</sup> edn), Edward Arnold, London, Melbourne, Auckland, Great Britain, 380-393, 393-402, 405-407.
  5. Wortmann RI, Kelley WN (2001) "Crystal-associated synovitis. Gout and hyperuricemia". In: Ruddy Sh, Harris ED jr, Sledge CB, Kelly's Textbook of Rheumatology. (6<sup>th</sup> edn), WB Saunders Company: A division of Harcourt Brace & Company, Philadelphia, London, New York, St. Louis, Sydney, Toronto, 1339-1376.
  6. Reginato AJ, Reginato AM (2001) "Diseases associated with deposition of calcium pyrophosphate or hydroxyapatite". In: Ruddy Sh, Harris ED jr, Sledge CB, Kelly's Textbook of Rheumatology. (6<sup>th</sup> edn). WB Saunders Company: A division of Harcourt Brace & Company, Philadelphia, London, New York, St. Louis, Sydney, Toronto, 1377-1390.
  7. McCarty DJ, Lehr RJ, Halverson PB (1983) Crystal population in human synovial fluid - Identification of apatite, octocalcium phosphate, and tricalcium phosphate. *Arthritis and Rheumatism* 26: 1220-1224
  8. Fassbender HG (2002) "Crystal-associated arthropathies". In: Fassbender HG, Pathology and pathobiology of rheumatic diseases. (2<sup>nd</sup> edn), Springer-Verlag, Berlin, Heidelberg, New York, Germany, 353-369.
  9. Mohr W (2000) "Stoffwechselkrankheiten: Gicht, Kalziumpyrophosphate-Arthropathie, Apatitkrankheiten". In: Mohr W, Gelenkpathologie, historische Grundlagen, Ursachen und Entwicklungen von Gelenkleiden und ihre Pathomorphologie. (1<sup>st</sup> edn), Springer-Verlag, Berlin, Heidelberg, Germany, 181-193, 193-201, 201-212.
  10. Gupta SJ (2002) Crystal induced arthritis: An overview. *J Indian Rheumatol Assoc* 10: 5-13.
  11. Neogi T, Jansen TLThA, Dalbeth N, Fransen J, Schumacher HR (2015) 2015 Gout classification criteria. *Arthritis and Rheumatology* 67: 2557-2568.
  12. Rosenthal AK, Ryan LM (2016) Calcium Pyrophosphate Deposition Disease. *N Engl J Med* 374: 2575-2584.
  13. Dieppe PA, Crocker P, Huskisson EC, Willoughby DA (1976) Apatite deposition disease. A new arthropathy. *Lancet* 307: 266-269.
  14. Dieppe PA (1981) Milwaukee shoulder. *Br Med J (Clin Res Ed)* 283: 1488-1489.
  15. Bély M, Krutsay M (2013) Az urát-kristályok kimutatásának egyszerű módszere formalin fixált szövetmintákon (A simple method to detect urate crystals in formalin fixed tissue samples). *Lege Artis Medicinae (LAM)* 23: 271-275.
  16. Bély M, Krutsay M (2013) A simple method to demonstrate urate crystals in formalin fixed tissue. *Journal of Autoimmune Diseases and Rheumatology (JADR)* 1: 46-49.
  17. Lillie RD (1954) "Von Kossa's method" and "Uric acid and urates; Schultz staining". In: Lillie RD, Histopathologic technique and practical histochemistry. The Blakiston Division McGraw-Hill Book Company, New York, Toronto, London, 264-265, 153.
  18. Pearse AGE (1985) "Hexamine silver method for uric acid". In: Pearse AGE, Histochemistry theoretical and applied. Churchill Livingstone, Edinburgh, London, Melbourne, New York, 1012, 1026.
  19. Vacca LL (1985) "Alizarin red S" and "De Galantha's method". In: Vacca LL, Laboratory manual of histochemistry. Raven Press, New York, 333-334, 409.
  20. Carson FL (1990) "Mayer's hematoxylin" and "Gömöri's methenamine silver method for urates" In: Carson FL, Histotechnology. ASCP Press, Chicago, 100-103, 222-223.
  21. McManus JFA, Mowry RW (1960) "Methods of general utility for the routine study of tissues", "Sodium Alizarin sulfonate stain for calcium" and "Von Kossa's method for phosphates and carbonates". In: McManus JFA, Mowry RW, Staining methods, histologic and histochemical. Hoeber PB Inc, New York, 55-72, 193-194, 201.
  22. Bély M, Apáthy Á (2013) Mönckeberg sclerosis - kristály indukálta angiopathia (Mönckeberg's sclerosis: crystal-induced angiopathy). *Orvosi Hetilap* 154: 908-913.
  23. BélyM, Apáthy A (2014) Functional role of hydroxyapatite crystals in Monckeberg's Arteriosclerosis. *Journal of Cardiovascular Disease (JCvD)* 2: 228-234.
  24. Bély M, Apáthy A (2014) A simple method for the microscopic identification of calcium pyrophosphate dihydrate and hydroxyapatite deposits in metabolic and crystal induced diseases. *Annals of the Rheumatic Diseases* 73: 1081.
  25. Bély M, Apáthy Á (2016) A simple method of diagnostic pathology for identification of crystal deposits in metabolic and crystal induced diseases. *Structural Chemistry & Crystallography Communication* 2: 1-15.
  26. Lentner C (1982) "Statistical methods". In: Lentner C, Diem K, Seldrup J, Geigy scientific tables. (8<sup>th</sup> edn), Ciba-Geigy Limited, Basle, Switzerland, 2: 227.
  27. Halverson PB, Garancis JC, McCarty DJ (1984) Histopathological and ultrastructural studies of synovium in Milwaukee shoulder syndrome--A basic calcium phosphate crystal arthropathy. *Ann Rheum Dis* 43: 734-741.
  28. Forster ChJ, Oglesby RJ, Szkutnik AJ, Roberts JR (2009) Positive Alizarin Red Clumps in Milwaukee Shoulder Syndrome (Letter). *The Journal of Rheumatology* 36: 2853.
  29. Yang JH, Oh KJ, Pandher DS (2011) Hydroxyapatite crystal deposition causing rapidly destructive arthropathy of the hip joint. *Indian Journal of Orthopedics* 45: 569-572.
  30. Paul H, Reginato AJ, Schumacher HR (1983) Alizarin red S staining as a screening test to detect calcium compounds in synovial fluid. *Arthritis Rheum* 26: 191-200.
  31. Shoji K (1993) Alizarin red S staining of calcium compound crystals in synovial fluid. [Article in Japanese] *Nihon Seikeigeka Gakkai Zasshi* 67: 201-210.
  32. Bély M, Krutsay M (2013) A hisztokémia egy megdőlni látszó dogmája - Az urát kristályok szövettani kimutathatósága (A common error in histochemistry seems to be changing). *Lege Artis Medicinae (LAM)* 23: 37-39.
  33. Bély M, Krutsay M (2013) A hisztokémia egy megdőlni látszó dogmája - Az urát kristályok szövettani kimutathatósága (A tenet of histochemistry that seems to be refuted - Histologically detectable urate crystals). *LAM-KID* 3: 23-26.
  34. Bély M, Krutsay M (2013) Az elődök igazsága - Záró gondolatok az urát-kristályok oldhatóságáról-oldekonyságáról (Our predecessors were right - Closing remarks on the solubility of urate crystals in microscopic specimens). *LAM-KID* 23: 17-21.
  35. Balogh K (2013) Associate Professor of Pathology, Harvard Medical School Personal communication.